

A 20 year old male admitted for complications of Beta Thalassemia Intermediate

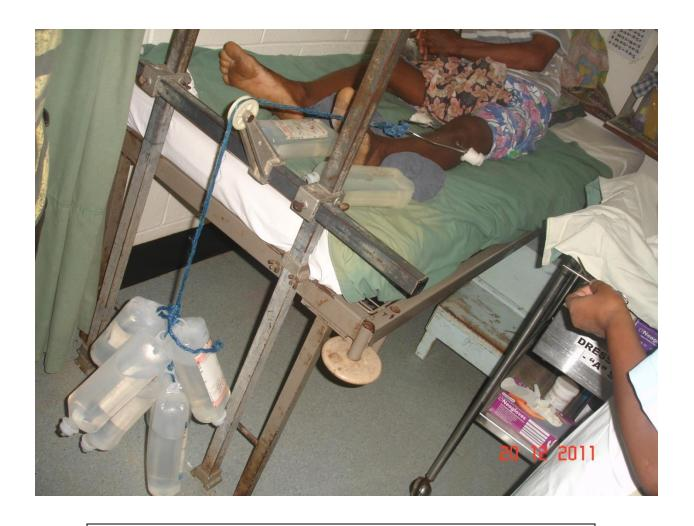

A man with fractured femur having traction using IV bottles for weights

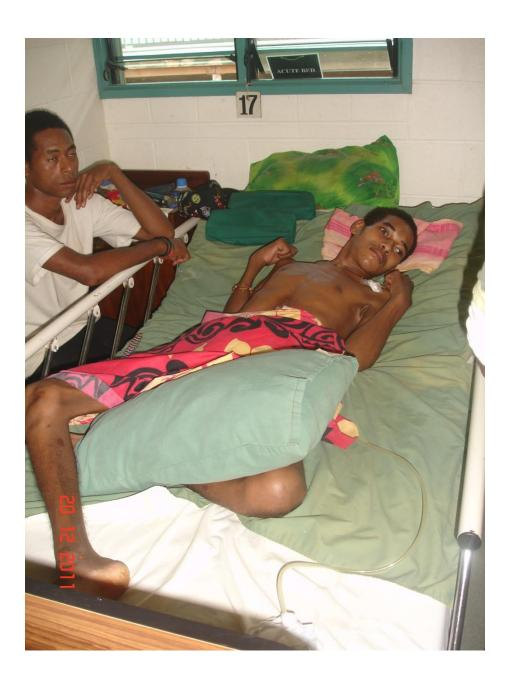

Young man left in bedbound state due to head trauma



The beach of Deka Deka island with the islands of Doini, Logia and Samarai nearby



Beds at the Garuahi provincial health centre



Health information painted on the walls of the Garuahi health centre



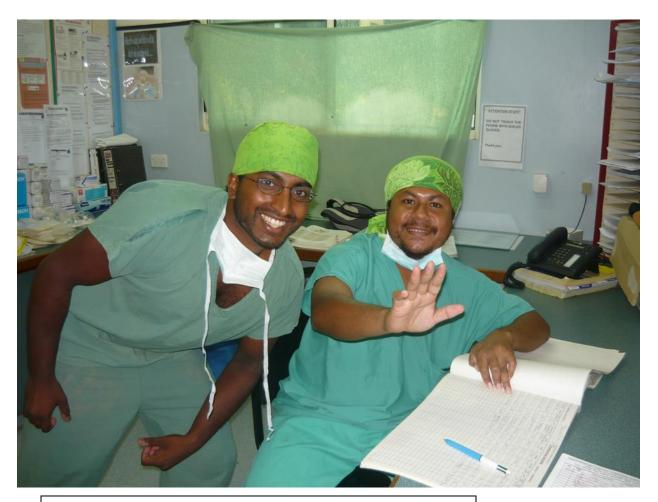

Myself and Dr James the surgical registrar



The local group of kids we hung out with